Table of Contents

FROM THE EDITOR

'All that wheezes is not asthma'—a reminder that the physical examination matters 193

In the evaluation of a patient with undefined respiratory symptoms, the physical examination can provide clues to the diagnosis and direct further testing.

Brian F. Mandell, MD, PhD

THE CLINICAL PICTURE

Palatal mass with an overlying white lesion 199

The patient had no symptoms related to the mass, and computed tomography did not show any notable abnormalities.

Takuma Watanabe, DDS, PhD

GUIDELINES TO PRACTICE

Updated guidelines for pharmacologic treatment of perinatal depression: Understanding medication options 201

In a guideline update, the American College of Obstetricians and Gynecologists now recommends using pharmacotherapy to treat perinatal depression, with selective serotonin reuptake inhibitors as first-line medications.

Rebeca Ortiz Worthington, MD, MS, CLC; Zehra Aftab, MD; Nicole Leong, MD, MS; Jason Alexander, MD

EDITORIAL

Treating perinatal mood and anxiety disorders: A call to action 207

Perinatal mood and anxiety disorders remain untreated in 3 of 4 affected individuals giving birth.

Lulu Zhao, MD

SYMPTOMS TO DIAGNOSIS

A 20-year-old woman with a 9-year history of shortness of breath 211

The patient had been given diagnoses of bronchitis, asthma, and COVID-19, and was previously treated with antibiotics as well as inhaled bronchodilators and steroids.

Jack Johnson, OMS-1; Karishma Lukose, MS4; Mary C. Labanowski, MD

CONTINUED ON PAGE 192

Upcoming Features

- Reversing fibrosis in MASH—beyond telling patients to lose weight
- Sex-specific risk factors for stroke: What the AHA/ASA guidelines say

CONTINUED FROM PAGE 191

INTERPRETING KEY TRIALS

Interpreting the DIGIT-HF trial: Time for a new look at digitalis? 218

Digitoxin reduced the risk of death or first hospitalization for heart failure in patients with symptomatic heart failure with reduced ejection fraction who were already being treated with guideline-directed medical therapy.

Enmanuel A. Leiva-Murillo, MD; Oriol Ventosa-Blázquez, MD; Eduard Solé-González, MD, PhD

REVIEW

Complement inhibition: A whole new world 227

As these medications enter the mainstream, understanding the complement system and the benefits and risks of therapeutic blockade has become crucial for optimal patient care.

Nicholas Salupo, DO; Korey Bartolomeo, DO; Elias Bassil, MD; Corey Cavanaugh, DO; Georges Nakhoul, MD, MEd; Jonathan Taliercio, DO; Ali Mehdi, MD, MEd

EDITORIAL

Clinical application of the complement system: A historical perspective 237

Now that our understanding of complement has evolved to therapeutic targeting of components of the cascade in a wide range of diseases, it is time to give the complement system another look.

Adam J. Brown, MD

REVIEW CME MOC

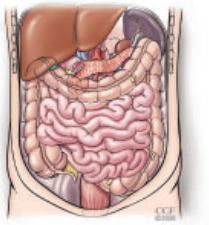

Gastrointestinal disorders in patients with diabetes mellitus: A practical guide for primary care 241

Gastrointestinal disorders are common in patients with diabetes mellitus and can be linked to diabetes itself, its complications, or medications used to treat it.

Magnus Chun, MD; Amrit Narwan, MD; Ryan Parto, MD; Andrew John Cruz, MD; Jiayi Ge, MD; Zan Ferrin, DO; Namrita George, DO; Evelyn Kue, DO; Adam Khattak, DO; Vignan Manne, MD; Amber Champion, MD

LETTERS TO THE EDITOR

Finding the cause of severe hypokalemia 198

Philip S. Mehler, MD; Dennis Gibson, MD

In Reply: Finding the cause of severe hypokalemia 198

Enmanuel A. Leiva-Murillo, MD; Erwin Bechtold-Javier, MD; Pol Candela-Parrilla, MD; Ana Matas-García, MD, PhD

DEPARTMENTS

CME Calendar 196

CME/MOC Instructions Inside back cover